What is the best diagnosis?

- A. Palisaded and encapsulated neuroma
- B. Traumatic neuroma
- C. Neurofibroma
- D. Neurilemmoma
- E. Spindle cell lipoma

Palisaded and encapsulated neuroma

Circumscribed dermal tumor



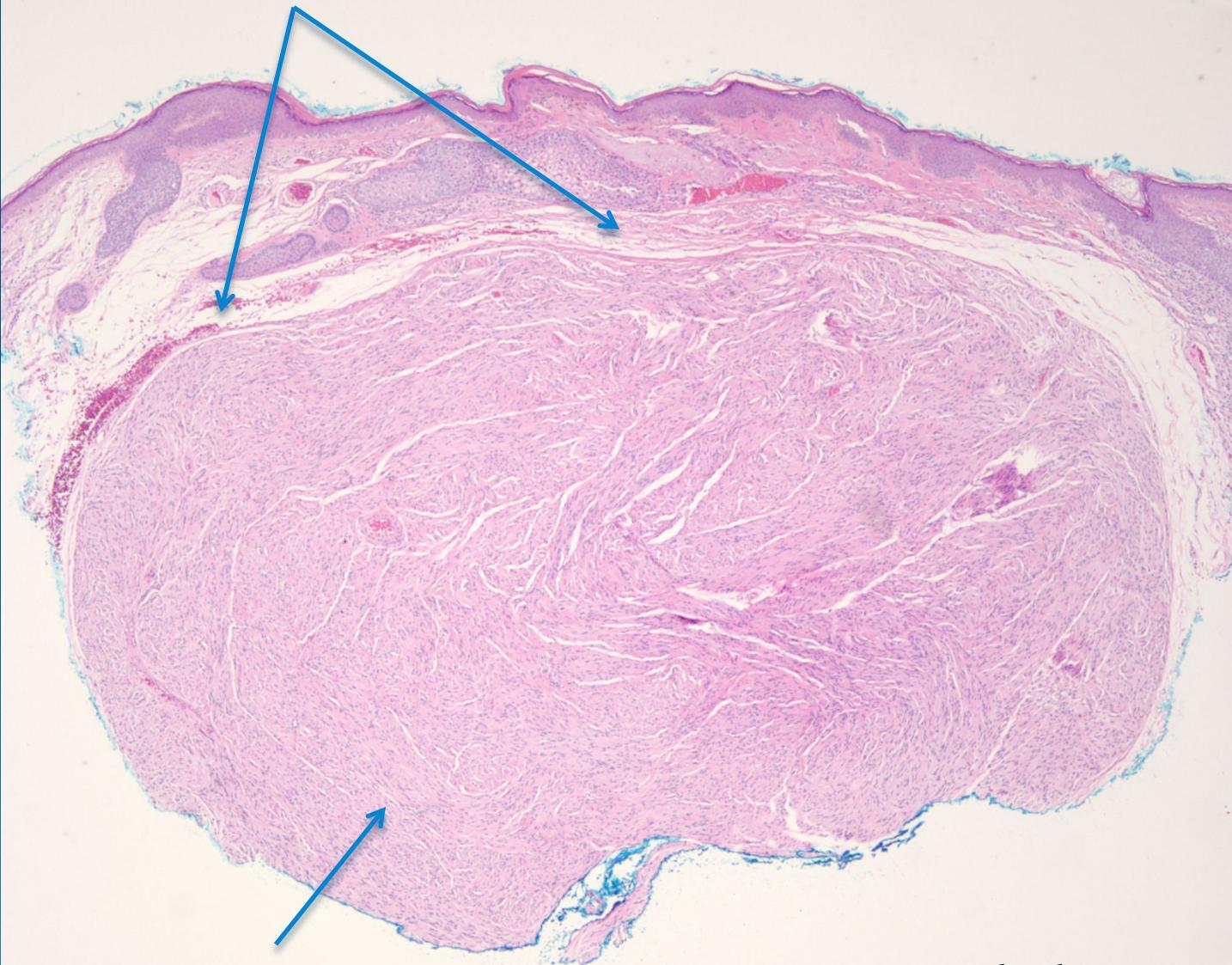

Wavy spindle cells arranged in
Intersecting fascicles

No Verocay bodies or
significant mucinosis